**Figure 1. Twelve-lead resting ECG (paper speed 25 mm/s) showing normal sinus rhythm with a short PQ interval, but there is no clear "Delta" wave in any lead**



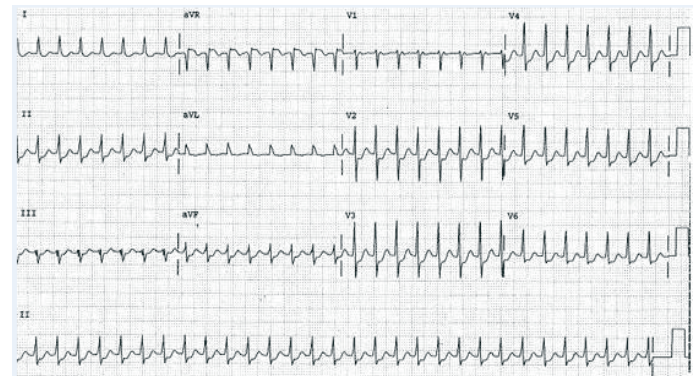

**Figure 2. Twelve-lead ECG taken during supraventricular tachycardia (paper speed 25 mm/s)**



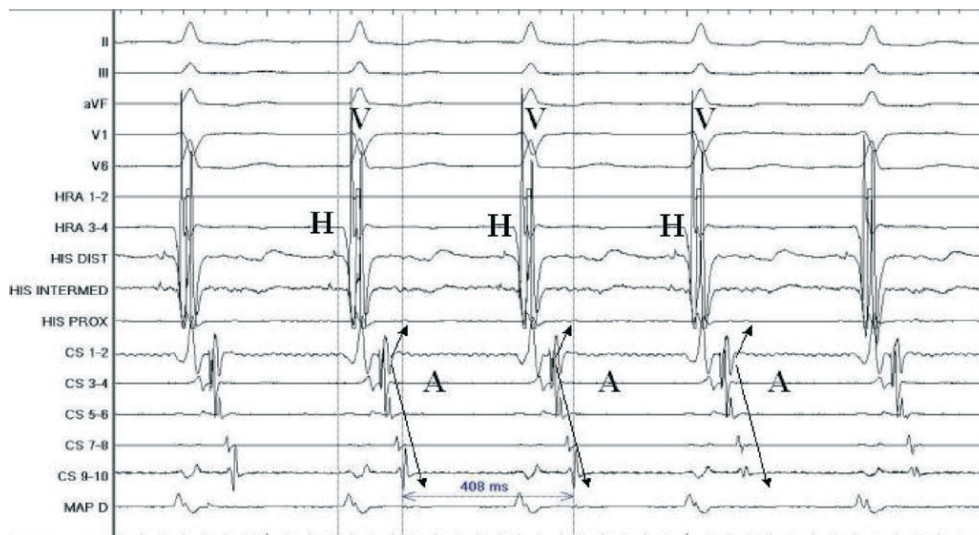

**Figure 3. Intracardiac recordings taken during the electrophysiology study (paper speed 100 mm/s) Five surface ECG (I,II,III,AVF, V1,V2)/ HRA in the right ventricle, HIS bundle region (HISd,HISi,HISp)/ Decapolar CS catheter (CS 1-2 is the distal pole)/ MAPd bipolar recording from the mapping catheter, MAPd located in the anterior part of the mitral valve**

**What are the likely possibilities?**

- A. AVNRT
- B. Concealed left accessory pathway
- C. Right-sided accessory pathway
- D. Atrial flutter with 1:1 conduction

Ayan Abdrakhmanov, Zhandos Esilbayev  
Department of Interventional Arrhythmology  
National Research Cardiac Surgery Center  
Nur-Sultan, Kazakhstan

**Peer-review:** Internal

**Conflict of interest:** None to declare

**Authorship:** A.A. and Z.E. equally contributed to preparation of quiz

**Acknowledgement and funding:** None to declare

**Address for Correspondence:** Ayan Abdrakhmanov, Department of Interventional Arrhythmology, National Research Cardiac Surgery Center, Nur-Sultan, Kazakhstan, Email: ayan-3@mail.ru

**Received:** 24.01.2019 **Accepted:** 25.01.2019

**Copyright © 2019 Heart, Vessels and Transplantation**